ECG Quiz 74

CASSA
CARDIAC ARRHYTHMIA SOCIETY OF SOUTHERN AFRICA
A SPECIAL INTEREST GROUP OF SA HEART®

Rob Scott Millar and Ashley Chin
Cardiac Clinic, University of Cape Town/ Groote Schuur Hospital
Cardiac Arrhythmia Society of Southern Africa (CASSA)

Email:
rob.scottmillar@gmail.com

RS Millar https://orcid.org/0000-0002-5608-0623
A Chin https://orcid.org/0000-0001-6930-3673
DOI: https://doi.org/10.24170/22-4-9195 | https://doi.org/10.24170/22-4-9196
Creative Commons License - CC BY-NC-ND 4.0

The ECG (electrocardiogram) is from a 42-year-old woman who developed palpitations for the first time and presented to an emergency unit (EU).

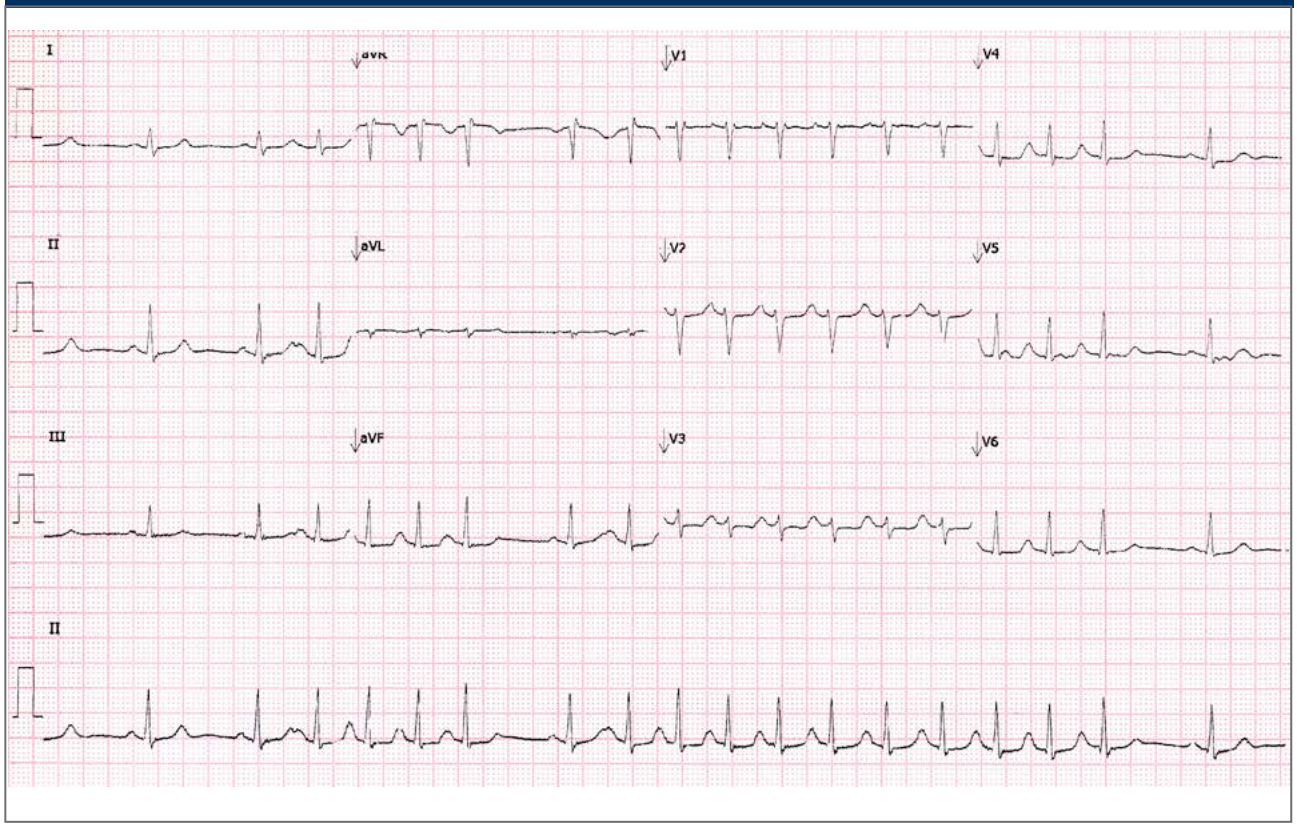

QUESTION 1: Which one of the following is the best ECG diagnosis?

a. Atrial fibrillation.
b. Atrial flutter with variable atrioventricular (AV) block.
c. AV node re-entry tachycardia (AVNRT).
d. Atrial tachycardia.
e. Atrial tachycardia with intermittent exit block.